1

2 **Figure 3.** CTA of a patient with acute type A aortic dissection and suspicion of COVID-19

3 disease due to unspecific pulmonary infiltrates



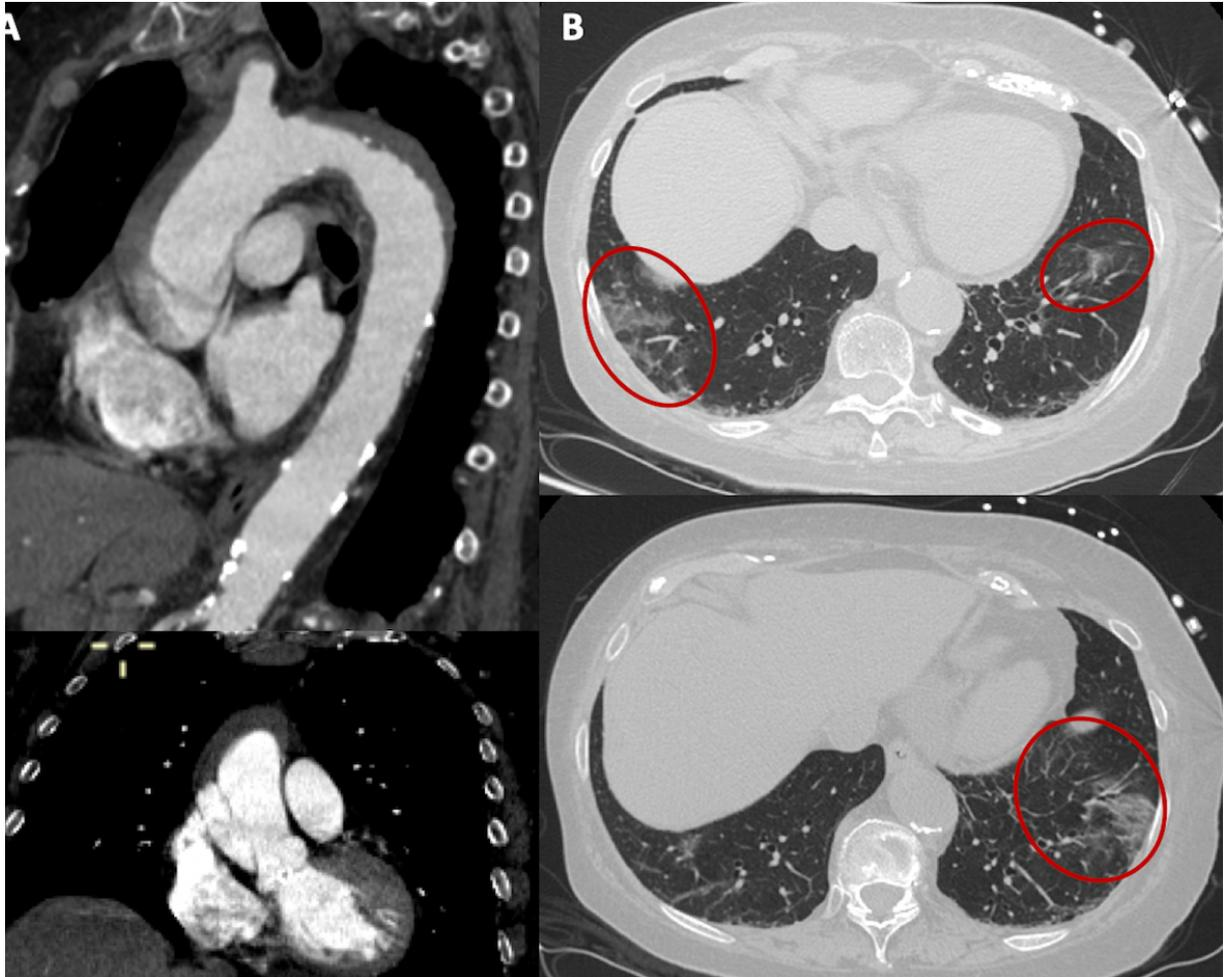

4

5