A case for the use of chemotherapy in hereditary optic neuropathies: successful administration of cisplatin/etoposide in a male patient with testicular seminoma and Leber's Hereditary Optic Neuropathy

Jean-Luc Vrisakis¹, Clare Fraser², Udit Nindra³, Adel Shahnam⁴, and Peter Grimison⁵

¹Royal Prince Alfred Hospital ²The University of Sydney Save Sight Institute ³Liverpool Cancer Therapy Centre ⁴Peter MacCallum Cancer Centre ⁵Chris O'Brien Lifehouse

November 14, 2023

A case for the use of chemotherapy in hereditary mitochondrial optic neuropathies: successful administration of cisplatin/etoposide in a male patient with testicular seminoma and Leber's Hereditary Optic Neuropathy

Vrisakis J, Fraser C.L., Shahnam A, Nindra U, Grimison P

Corresponding Author:

Dr Jean-Luc Vrisakis Email: jeanluc.vrisakis@health.nsw.gov.au Affiliations: Division of Medicine, Royal Prince Alfred Hospital, Sydney, Australia

Co-Authors:

A/Prof Peter Grimison M.B.B.S. (Hons) M.P.H. Ph.D. Email: peter.grimison@lh.org.au Affiliations: Department of Medical Oncology, Chris O'Brien Lifehouse, Sydney, Australia Clinical Associate Professor, Sydney Medical School, University of Sydney A/Prof Clare L. Fraser M.B.B.S. (Hons) MMed NANOS FRANZCO Email: clare.fraser@sydney.edu.au Affiliations: Faculty of Medicine and Health, SAVE SIGHT INSTITUTE, University of Sydney, Sydney, Australia Department of Ophthalmology, Sydney and Sydney Eye Hospital

Dr Adel Shahnam: M.C.h.D Email: adel.shahnam@petermac.org Affiliations: Peter MacCallum Cancer Centre, Melbourne, Victoria, Australia

Dr Udit Nindra M.B.B.S Email: Udit.Nindra@health.nsw.gov.au Affiliations: Cancer Therapy Centre, Liverpool Hospital, Sydney, Australia

Manuscript Type: Case reportTarget Journal: Clinical Case Reports.Maximum number of words: 3000 words

Text Word Count: 1638

Number of tables and figures : 1

Keywords: Oncology, Ophthalmology**MeSH terms:** Optic Atrophy, Hereditary, Leber; Antineoplastic agents; Seminoma; Toxic Optic Neuropathy

FUNDING INFORMATION:

None.

CONFLICT OF INTEREST DISCLOSURE:

The authors declare that they have no conflict of interest.

ETHICS APPROVAL STATEMENT:

None.

PATIENT CONSENT STATEMENT:

Written informed consent was obtained from the patient for publication of this case report in accordance with the journal's patient consent policy.

DATA AVAILABILITY STATEMENT:

The data that support the findings of this study are available from the authors are available upon reasonable request.

KEY CLINICAL MESSAGE: We report on the successful use of chemotherapy for treatment of stage 2B testicular seminoma in a carrier of the Leber's Hereditary Optic Neuropathy 11778 mitochondrial mutation. Neurotoxic chemotherapy may not prompt disease conversion.

INTRODUCTION:

Leber's hereditary optic neuropathy (LHON) is one of the most prevalent inherited mitochondrial disorders and of these, the most common mitochondrial optic neuropathy. The condition has been reported to be held as a carrier gene mutation in up to 1 in 9000 people and affect as many as 1 in 30,000 individuals of European ancestry. It exhibits a heavy male predominance with 80-90% of those affected being male. The disorder typically presents within the second and third decade of life and is characterised by progressive optic neuropathy which can result in irreversible bilateral central vision loss. Therapies for LHON are limited with only one treatment registered for use (Idebenone) and ongoing clinical trials for other disease modifying treatments including gene therapy.

The disorder is most commonly caused by mutations on nucleotide positions 3460, 11778, and 14484 of mitochondrial DNA. These mutations predominantly affect genes encoding the subunit proteins of NADH dehydrogenase or complex I in the mitochondrial respiratory chain. This is thought to result in dysfunction of oxidative phosphorylation with reduced adenosine triphosphate production and an increase in reactive oxygen species. Cybrid experimentation on cell lines transmutated with mitochondrial DNA (mtDNA) possessing these LHON associated mutations have demonstrated greater susceptibility to apoptotic cell death via the fatty acid synthesis (FAS) and apoptosis inducing factor pathways. These changes are thought to subsequently result in retinal ganglion cell degeneration and consequent optic neuropathy.

Environmental exposures including toxic medications, smoking and significant alcohol intake have been associated with activation of disease in carriers resulting in vision loss. For this reason, LHON patients with malignancy have presented a therapeutic dilemma, balancing a fear of chemotherapy induced vision loss against the threat of the malignancy requiring treatment.

CASE HISTORY

A 31-year-old male had been diagnosed as a carrier of the LHON 11778 mutation after familial genetic testing prompted by a relative's diagnosis of LHON. His maternal uncle had become blind at age 28 following a course of antibiotic therapy, possibly compounded by other behavioural and environmental exposures including excess alcohol intake and passive smoking. Our patient had not experienced any visual loss.

Localised testicular cancer was diagnosed in our patient following investigations for infertility. In 2016, a left sided testicular mass was identified on scrotal ultrasound. Staging imaging showed no evidence of metastatic disease. A left orchidectomy was performed with histopathology demonstrating 45mm (pT1) pure seminoma

without lympho-vascular invasion and no rete testis involvement. Adjuvant chemotherapy was discussed but due to the low risk of recurrence and concern regarding chemotherapy induced conversion of LHON, the patient instead chose to undergo active surveillance.

PROGRESSION, INVESTIGATIONS AND TREATMENT:

Surveillance imaging 13 months post orchidectomy in 2017 with computed tomography (CT) abdomen pelvis (Figure 1) demonstrated disease recurrence and progression to metastatic testicular seminoma stage 2B, with evidence of a new 37mm para-aortic lymph node. Positron Emission Tomography (PET) imaging confirmed an isolated glucose avid lesion consistent with a site of active disease. He was referred for radiotherapy due to concerns for LHON conversion secondary to cisplatin-based chemotherapy (BEP). The patient was deemed not suitable for radiotherapy given unacceptable levels of left kidney irradiation required due to the extent of macroscopic disease and the tumour proximity to the renal hilum. The patient elected not to receive bleomycin given his uncle's reported conversion following exposure to glycopeptide antibiotic therapy and case reports of conversion in the literature following erythromycin, instead receiving four cycles of cisplatin and etoposide. High dose intravenous vitamin C was administered during the last week of each chemotherapy cycle, with a previous study reporting a benefit of supplementation in LHON. This was in addition to regular supplements Idebenone 500 mg daily and Coenzyme Q10 150 mg twice daily, taken in consultation with his neuro-ophthalmologist during treatment cycles.

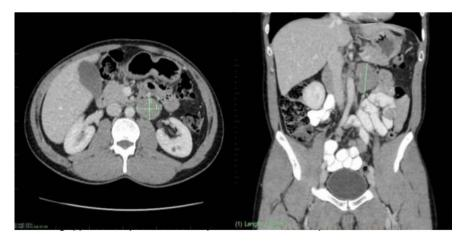

Figure 1: Surveillance imaging with CT abdomen/pelvis in 2017 demonstrating disease recurrence and progression to metastatic testicular seminoma stage 2B with evidence of new 37mm para-aortic lymph node.**OUTCOME AND FOLLOW-UP:**

Following treatment, interval resolution was seen in the left para-aortic lymph node on progress MRI in 2019. Our patient did develop transient grade 1 sensory neuropathy after cycle 2 of chemotherapy. There was no deterioration of vision during the course of the treatment and he currently remains asymptomatic from a visual perspective 5 years post completion of chemotherapy. He had no evidence of cancer recurrence and he was discharged from regular oncology follow up.

DISCUSSION:

Exposure to chemotherapy may conceivably represent an environmental trigger for LHON conversion, as the pathophysiology of LHON is postulated to involve cellular apoptotic sensitivity. Neurotoxicity is a wellknown possible complication of chemotherapy such as platinum agents, taxanes and bortezimib, typically occurring in a dose dependent fashion with pre-existing neuropathies serving as important potential risk factors. In this way, patients with congenital neuropathies presenting with malignancy pose a difficult challenge in selecting the appropriate chemotherapy regimen to both minimise toxicity and provide optimal efficacy. In consideration of the cytotoxics used in our case, although cisplatin commonly causes large fibre sensory neuropathy it could also have been thought to mediate mitochondrial damage relevant to the pathogenesis of LHON. Cisplatin preferentially has uptake in the dorsal root ganglia resulting in a dose dependent large fibre sensory neuropathy. The mechanism thought to underpin this involves DNA binding and interruption of synthesis which has been shown to cause inhibition of axonal growth, alterations to sensory ganglion cell body nucleoli and neuronal atrophy. These effects however may manifest at lower cumulative dose totals if risk factors including a background history of neuropathy are present. Cisplatin has also been shown to mediate mitochondrial damage in tumour bearing mice studies via the oxidation of proteins and lipids via decreased antioxidant activity and increased free radicals. Furthermore, data linkage studies have demonstrated an association between cisplatin-induced ototoxicity and mitochondrial haplogroup J (also associated with LHON). Cisplatin neuropathy could theoretically also be mediated via alternate mitochondrial pathways, affecting those with mitochondrial mutations who may be more vulnerable. It is interesting that despite these theoretical risks of exposure and the potential role for the mitochondrion in the pathogenesis of certain chemotherapy toxicity, this was not supported in our case. One explanation for this could be through viewing LHON as a disorder predominantly of 'mitochondrial dysfunction' as opposed to being mediated via the same cytotoxic biomolecular pathways in which chemotherapy classically exert their neuropathic effects. Other drugs which are known to cause conversion of LHON are associated with mitochondrial effects, including erythromycin which was shown to cause blindness in one LHON patient as well as inhibition of cybrids containing their 11778 mitochondrial DNA. On this basis, chemotherapeutic choice may then be analysed based on their risk to the mitochondrion and ROS generation rather than purely neuropathy risk. There are two other documented cases in the literature of successful administration of chemotherapy in LHON patients. The first case report detailed the successful treatment of a 36-year-old male with LHON (11778 mtDNA mutation) and stage IIA non-Hodgkin's lymphoma with six cycles of dose reduced cyclophosphamide, vincristine, epirubicin and prednisolone. The patient had no observed acute or chronic side effects for four years following treatment at the time of publication. An in vitro assay performed on the patient's mononuclear peripheral blood cells did not demonstrate altered vulnerability to Mafosfamide and hence authors concluded that the 11778 mutation did not clinically change cellular response to cytotoxic therapy. The second case involved use of intrathecal methotrexate for treatment of acute lymphoblastic leukemia in a three-year-old patient. Marked leuko-encephalopathic changes were observed on brain magnetic resonance imaging but measured language skills remained stable. No visual impairment or disease conversion as a consequence of therapy had been reported by the authors. It is interesting that methotrexate in this case did not cause conversion particularly given its folate inhibition has been shown to result in a severe optic neuropathy thought to be mediated by mitochondrial dysfunction, even resulting in similar visual field deficits as LHON in one case report. To our knowledge, and as noted by other studies, there are no documented cases of chemotherapeutics resulting in LHON conversion and blindness.

The relative safety of chemotherapy in LHON may be bolstered through the use of adjunct antioxidant treatments. Our patient was treated with high dose Vitamin C based on evidence of faster visual recovery for LHON patients noted in one study for those treated with Idebenone, Vitamin B2 and Vitamin C. Some studies have shown improved biochemical marker profiles, compound muscle action potential amplitudes and motor performance in rats with cisplatin induced neuropathy treated with Vitamin C. However, the role of chemoprotective agents more generally in mitigating the neurotoxicity of platin based chemotherapy agents remains controversial, with insufficient evidence to support routine use. There have been traditional concerns that treatment efficacy may be compromised by antioxidant activity, although this has not been supported in the literature as found by one systematic review. However, there could perhaps be a greater role for antioxidants in patients with pre-existing congenital neuropathies such as LHON who are undergoing cytotoxic therapy.

We would argue that LHON is not an absolute contraindication to use of chemotherapy. The incidence of neuropathy associated with a specific chemotherapy drug does not appear to increase the risk of LHON, and instead selection should be based on risk of mitochondrial effects. This case demonstrates a further example of a case of hereditary optic neuropathy without conversion following exposure to cytotoxic therapy. We would propose the need for further studies to assess the safety of chemotherapeutic regimens in these patients to prevent an entire cohort of individuals from being excluded from potentially efficacious lines of treatment which may not necessarily pose the risks previously thought.

AUTHOR CONTRIBUTIONS:

Jean-Luc Vrisakis : Writing – original manuscript, writing - review and editing. Adel Shahnam: writing – review and editing. Udit Nindra: Writing – review and editing.Clare Fraser: Writing – review and editing. Peter Grimison: Conceptualisation, supervision, writing – review and editing.

ACKNOWLEDGEMENTS:None.

