

DISSEMINATED LUPUS VULGARIS WITHOUT UNDERLYING ACTIVE PULMONARY TUBERCULOSIS: A CASE REPORT OF AN ATYPICAL PRESENTATION

Prajwal Pudasaini¹, Sushil Paudel², Sagar G.C², Sadiksha Adhikari², and Prashanta Pudasaini³

¹Gandaki Medical College Teaching Hospital and Research Center Pvt Ltd

²Civil Service Hospital

³Kathmandu Medical College and Teaching Hospital

September 6, 2022

Abstract

Lupus vulgaris is a paucibacillary form of cutaneous tuberculosis occurring in those with high immunity. Given the high degree of immunity that underlies this chronic disease, lesion is usually localized and disseminated forms are uncommon. our case of disseminated disease without underlying active pulmonary tubercular foci was an interesting finding

Hosted file

Disseminated Lupus Vulgaris A rare case report.docx available at <https://authorea.com/users/435892/articles/584958-disseminated-lupus-vulgaris-without-underlying-active-pulmonary-tuberculosis-a-case-report-of-an-atypical-presentation>

BEFORE TREATMENT WITH ATT



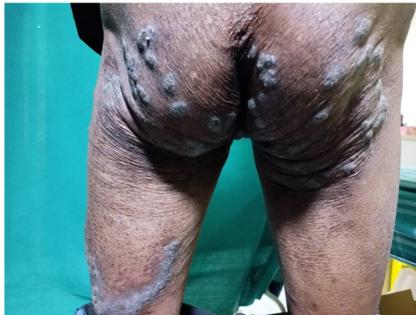

AFTER 2 MONTHS OF TREATMENT WITH ATT



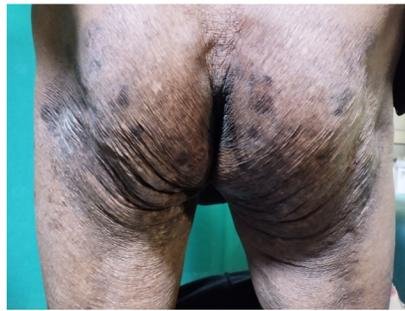

BEFORE TREATMENT WITH ATT



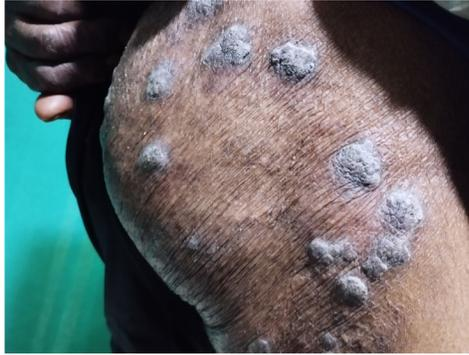

AFTER 2 MONTHS OF TREATMENT WITH ATT



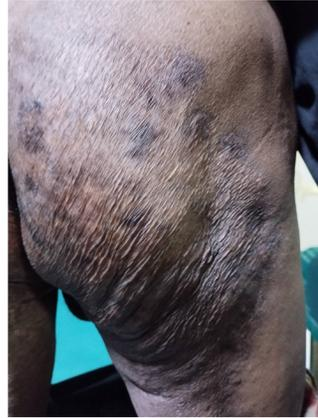

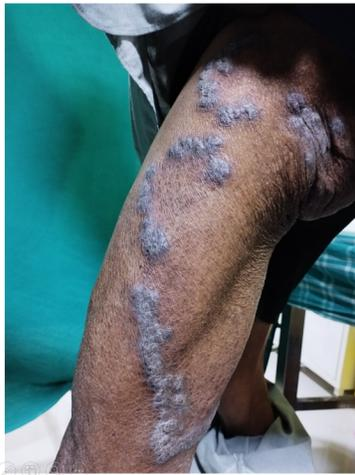

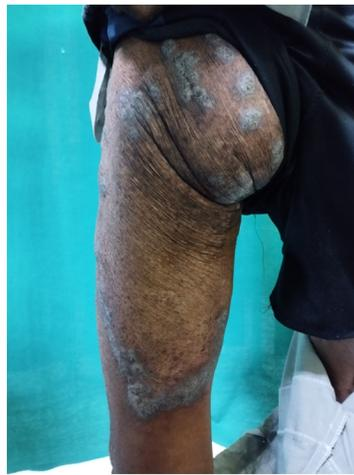

◀ ⌂ 🔍 📄 📷



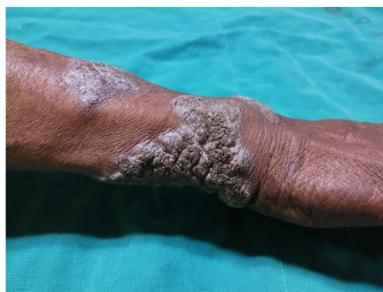

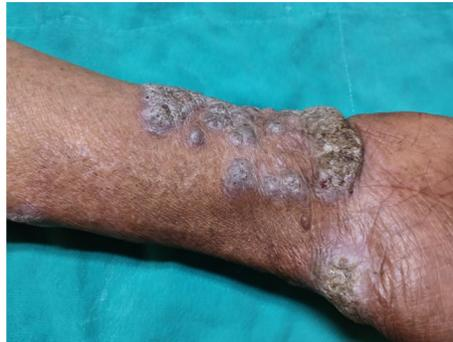

◀ ⌂ 🔍 📄 📷