What is a Hill-Sachs lesion?

Jae Yun Jeong¹, Thor Stead², Jenna Kwon¹, and Latha Ganti³

July 18, 2021

Abstract

A patient with seizure disorder history was referred for right shoulder dislocation. Post-reduction radiographs revealed a large Hill-Sachs deformity. Patient factors were important in determining the treatment.

Hosted file

Hill-Sachs deformity_Clin case image.pdf available at https://authorea.com/users/426254/articles/530811-what-is-a-hill-sachs-lesion



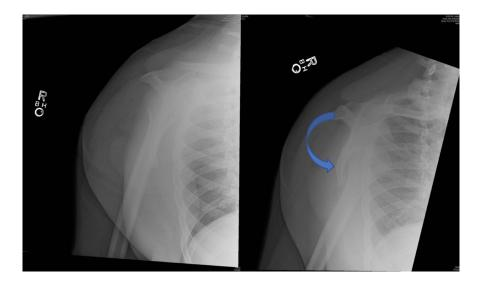

¹Brown University

²Warren Alpert Medical School of Brown University

³University of Central Florida

