

A novel percutaneous strategy to chronic total occlusion of the native right coronary artery and associated vein graft aneurysm and giant pseudoaneurysm

Thet Hnin¹, Amit Mandal¹, Elliot Smith², Srikanth Iyengar¹, Constantinos Missouris¹, and Christopher Baker³

¹Wexham Park Hospital

²Barts Health NHS Trust

³Hammersmith Hospital

August 11, 2020

Hosted file

Manuscript_J0CS.doc available at <https://authorea.com/users/350085/articles/475027-a-novel-percutaneous-strategy-to-chronic-total-occlusion-of-the-native-right-coronary-artery-and-associated-vein-graft-aneurysm-and-giant-pseudoaneurysm>





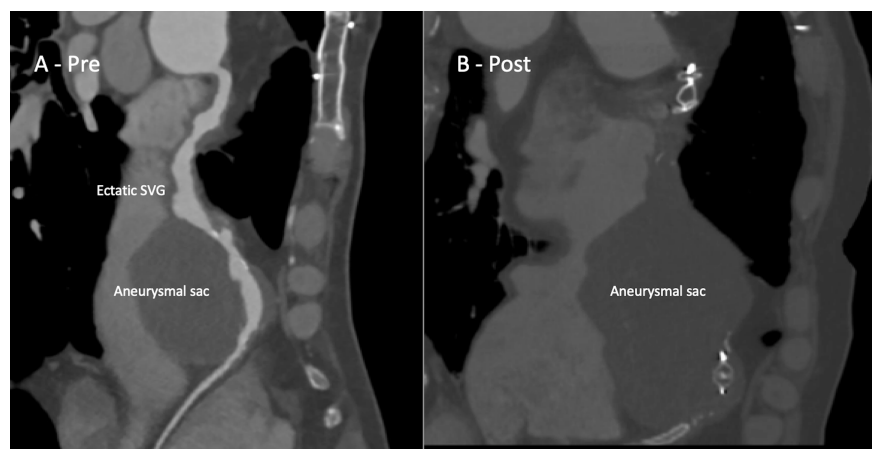

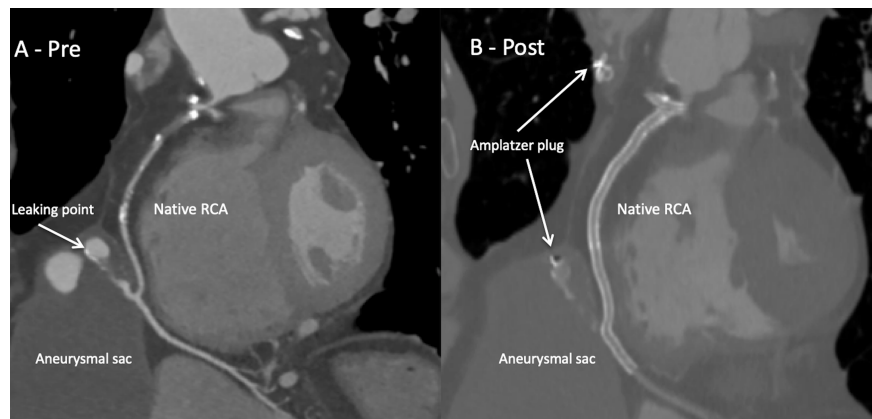

Hosted file

Video 1.mp4 available at <https://authorea.com/users/350085/articles/475027-a-novel-percutaneous-strategy-to-chronic-total-occlusion-of-the-native-right-coronary-artery-and-associated-vein-graft-aneurysm-and-giant-pseudoaneurysm>

Hosted file

Video 2.mp4 available at <https://authorea.com/users/350085/articles/475027-a-novel-percutaneous-strategy-to-chronic-total-occlusion-of-the-native-right-coronary-artery-and-associated-vein-graft-aneurysm-and-giant-pseudoaneurysm>

Hosted file

Video 3.mp4 available at <https://authorea.com/users/350085/articles/475027-a-novel-percutaneous-strategy-to-chronic-total-occlusion-of-the-native-right-coronary-artery-and-associated-vein-graft-aneurysm-and-giant-pseudoaneurysm>